

Papillary Fibroelastoma of the Tricuspid Valve: Case Report and Review of the Literature

Maryam Esmailzadeh MD, Maryam Moshkani Farahani MD,
Mohammad Jafar Hashemi MD, Nader Givetaj MD, Kambiz Mozaffari MD

Abstract

A 70-year-old man presented with exertional dyspnea and lower extremity edema. Cardiac examination was unremarkable. Transthoracic echocardiography disclosed a large mobile mass on the tricuspid valve. The patient was referred to surgery for the excision of the tumor. Histological examination revealed papillary fibroelastoma (*Iranian Heart Journal* 2008; 9 (2):62-64).

Key words: papillary fibroelastoma ■ heart tumor ■ tricuspid valve ■ echocardiography

Papillary fibroelastomas are rare, primary benign cardiac tumors most frequently located on the cardiac valves.¹ In order of frequency, they are the third most common primary cardiac tumors after myxomas and lipomas. Fibroelastomas are usually found by chance in post-mortem examinations. However, their prompt detection is of great importance because they are potential causes of systemic emboli, stroke, myocardial infarction, and sudden death.²⁻⁴ Right-sided localization is even more rare.⁵

Case report

A 70-year-old man presented with exertional dyspnea (functional class II) and lower extremity edema. The symptoms had begun 2-3 months previously. Physical examination was normal and laboratory tests showed no abnormality. Transthoracic and transesophageal echocardiography showed a large (25x18 mm) mobile, non-obstructing prolapsing mass on the atrial side of the anterior leaflet of the tricuspid valve with mild regurgitation (Fig. 1). Right ventricular function was normal.

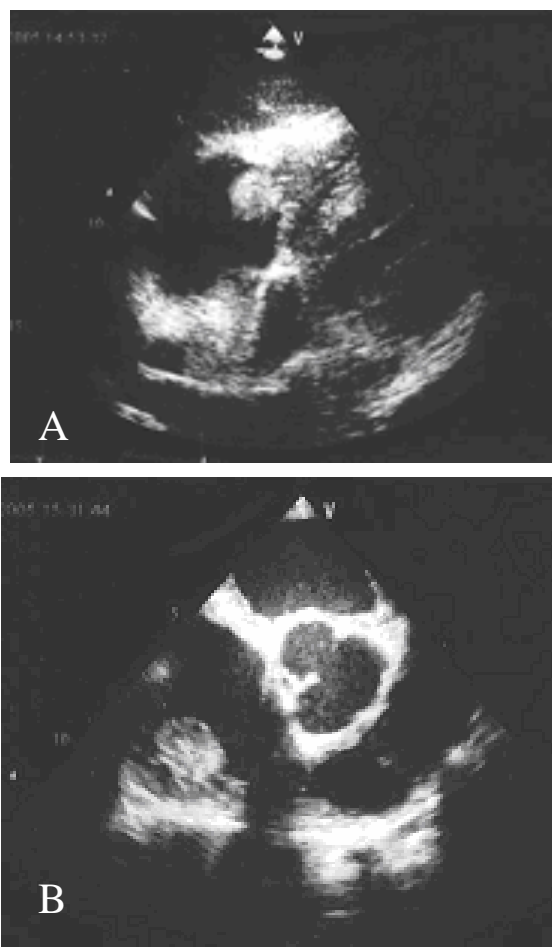

Fig. 1. A, transthoracic subcostal view and B, transesophageal RV inflow-outflow view

Received Jan., 30, 2007; Accepted for publication May 24, 2008.

From the Department of Echocardiography, Shaheed Rajaie Cardiovascular Medical Center, Tehran, Iran

Correspondence to: M. J. Hashemi MD, Shaheed Rajaie Cardiovascular Medical Center, Tehran, Iran

Email:Jeffreyklariz@yahoo.com

The patient underwent the surgical excision of the mass. Gross pathology revealed a trabeculated tumor attached to the anterior tricuspid valve leaflet. Microscopic examination showed multiple avascular papillary frond-like structures lined by endothelial cells, compatible with papillary fibroelastoma (Fig. 2).

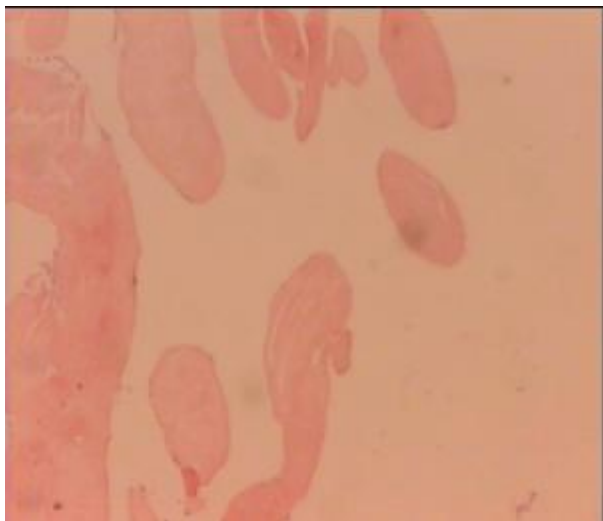

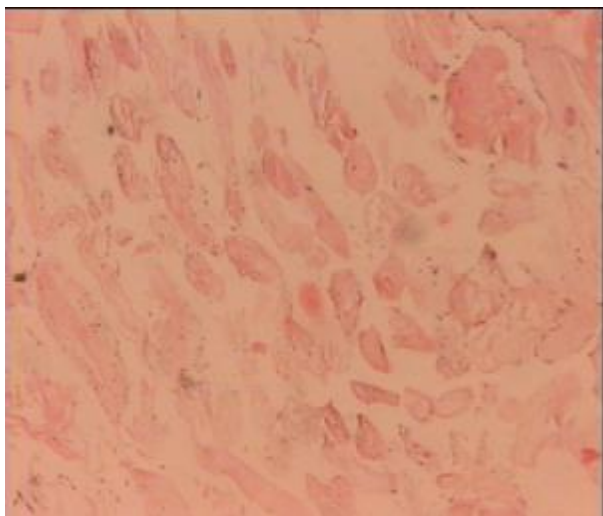

Fig. 2. Histopathology of resected tumor showing multiple frond-like papillary structures with coverage of endothelium.

Discussion

Papillary fibroelastomas represent 7.9% of benign primary cardiac tumors in adults.¹ Papillary fibroelastomas are the third most

common primary tumors of the heart.⁶ Approximately 90% of primary fibroelastomas arise from valvular tissue, most commonly from the aortic or mitral valves.^{7,8} In a study including 162 patients with papillary fibroelastomas,⁹ the age ranged from 5-86 (mean 60±16 years). They may be single or multiple, occurring more frequently on the ventricular surface of the semilunar valves and on the atrial surface of the atrioventricular valves.^{10,11} The tricuspid valve is most affected in children and the mitral and aortic valves in adults.¹¹ On gross anatomical examination, they resemble a sea anemone, consisting of multiple fingerlike fronds radiating from a stalk. Microscopically, each frond consists of a collagenous elastic core, surrounded by a mucopolysaccharide matrix and covered by endothelial cells.^{9,12}

The pathogenesis of papillary fibroelastomas remains unclear, but several possible explanations have been reported, including previous mechanical damage to the endothelium, iatrogenic factors, organizing thrombi, and a latent infectious mechanism due to cytomegalovirus.^{7,12,13} With the advent of echocardiography, an increasing number of papillary fibroelastomas have been diagnosed. Typical echocardiographic features include the following:

1. The tumor is round, oval, or irregular in appearance, with well-demarcated borders and a homogenous texture.
2. Nearly half of them have small, mobile stalks.^{9,14}

Sun et al. found that 99% of papillary fibroelastomas were less than 20 mm in the largest diameter.⁹ The largest reported one was 53 mm.¹⁵ They often cause systemic embolic events, such as cerebrovascular stroke and more rarely, myocardial infarction.¹⁶ This occurs because of their very friable and soft texture, as well as the creation of thrombi on their surface which may later embolize. Surgical removal of right-sided papillary fibroelastomas in asymptomatic patients is indicated only for large, mobile

tumors. The presence of a patent foramen ovale with a sizable right-to-left shunt is an additional consideration for surgery of the right-sided fibroelastomas. Asymptomatic patients with small, left-sided, non-mobile (no stalk) fibroelastomas are usually observed. However, fibroelastomas more than 1cm in size, especially if mobile, should be considered for excision, not least in patients with other cardiovascular diseases, young patients whose surgery would carry a low risk and those with a high cumulative risk for embolization.⁹

We describe a patient with a tricuspid valve fibroelastoma: an uncommon occurrence inasmuch as it was detected in an unusual location (tricuspid valve) and exceeded the usual size of less than 20 mm.

References

1. Edwards FH, Hale D, Cohen A, Thompson L, Pezzella AT, Virmani R. Primary cardiac valve tumors. *Ann Thorac Surg* 1991; 52: 1127-31.
2. Klarich KW, Enriquez Sarano M, Gura GM, Edwards WD, Tajik AJ, Seward JB: Papillary fibroelastoma: echocardiographic characteristics for diagnosis and pathologic correlation. *Am Coll Cardiol* 1997; 30: 784-790.
3. Mugge A, Daniel WG, Haverich A, Lichtlen PR: Diagnosis of non-infective cardiac mass lesions by two-dimensional echocardiography. Comparison of the transthoracic and transesophageal approaches. *Circulation* 1991; 83: 70-78.
4. Winkler M, Higgins CB: Suspected intracardiac masses: evaluation with MR imaging. *Radiol* 1987; 165: 117-122.
5. Targa L, Manfredi J, Tironi A, Gaglione E, Bianchi A, Corbara F, Muneretto C. Papillary fibroelastoma of the septal leaflet of the tricuspid valve. Report of a case and review of the literature. *Ital Heart J Suppl* 2003; 4(10): 862-5.
6. Eslami-Varzandeh F, Brun A. An unusual case of multiple papillary fibroelastoma, review of literature. *Cardiovasc Pathol* 12(3): 170-3
7. McAlister HA, Fenoglio JJ. Tumors of the cardiovascular system. In: *Atlas of Tumor Pathology. Second Series Fascicle 15.* Washington DC Armed Forces Institute of Pathology, 1978; 20-25.
8. Roberts WC. Papillary Fibroelastoma of the Heart. *Am J Cardiol* 1997; 80: 973-975.
9. Sun JP, Ashe CR, Yang XS, Cheng GG, Scalia GM, Massed AG, Griffin BP, Ratliff NB, Stewart WJ, Thomas JD. Clinical and echocardiographic characteristics of papillary fibroelastoma: a retrospective and prospective study in 162 patients. *Circulation* 2001; 103: 2687-93.
10. Lichtenstein HL, Lee JC, Stewart S. Papillary tumor of the heart: incidental finding at surgery. *Hum Pathol* 1979; 10: 473-5.
11. Hicks KA, Kovach JA, Frishberg DP, Wiley TM, Gurezak PB, Vernalis MN. Echocardiographic evaluation of papillary fibroelastoma: a case report and review of the literature. *J Am Soc Echocardiogr* 1996; 9: 353-60.
12. Almagro UA, Perry LS, Choi H, Pinator K. Papillary fibroelastoma of the heart. Report of six cases. *Arch Pathol Lab Med.* 1982; 106: 318-321.
13. Grandmongin D, Fayaf G, Monkussa D, Decoene C, Abolmaali K, Bodart JC, Limousin M, Waremborg H. Cardiac valve papillary fibroelastoma: clinical, histological and immunohistochemical studies and a physiopathogenic hypothesis. *J Heart Valve Dis* 2000; 9: 832-841.
14. Joffe II, Jacobs LE, Owen AN, Ioli A, Kotler MN. Rapid development of a papillary fibroelastoma with associated thrombosis: The role of transthoracic and transesophageal echocardiography. *Echocardiography* 1997; 14: 287-291.
15. Koji T, Fujioka M, Imai H, Komada T, Takeuchi M, Ichikawa T, Tameda Y, Sato F, Nakano T. Infected papillary fibroelastoma attached to the atrial septum. *Circ J* 2002; 66: 305-307.
16. Al Mohammad A, Pambakian H, Young C. Fibroelastoma: case report and review of the literature. *Heart* 1998; 79: 301-304